Images in Medicine

Complete Management of Maxillary Impacted and Dilacerated Central Incisor

RUBY SHAH



Keywords: Impacted teeth, Mixed dentition, Ribbond, Space regained, Surgical extraction, Trauma

A 10-year-old male child reported to a dental clinic with a chief complaint of missing upper anterior tooth since four years after the fall of the primary tooth [Table/Fig-1]. Parents gave history of trauma at the age around two years due to a fall from the table which resulted in intrusion of the primary left maxillary central incisor. At that time as per the parents, the dentist in local community advised them dietary instructions and medication for pain. The intruded primary tooth re-erupted spontaneously and exfoliated at normal time.

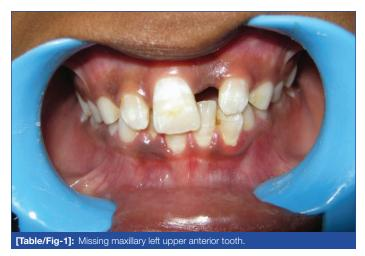

The intraoral clinical examination revealed healthy mixed dentition with well formed labial mucosa and missing tooth number 21 with bulge on the palatal mucosa of 21 [Table/Fig-2]. Sagittal section of Cone Beam Computed Tomography (CBCT) revealed that the impacted tooth was located palatally close to palatal cortical bone, palatal angulation and dilacerated at cementoenamel junction [Table/Fig-3a,b].

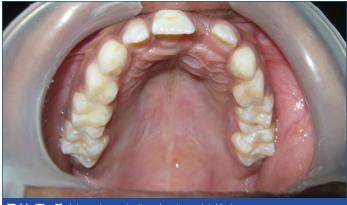

[Table/Fig-2]: Intraoral examination showing palatal bulge

Various treatment options were considered like surgical removal of the dilacerated tooth and then restoring with a bridge or implant after orthodontic space opening when growth had stabilised. Extraction of the impacted tooth, orthodontic treatment for spacing correction and prosthodontic restoration of the left lateral incisor as the central incisor after growth seizes; orthodontic space opening, and orthodontic

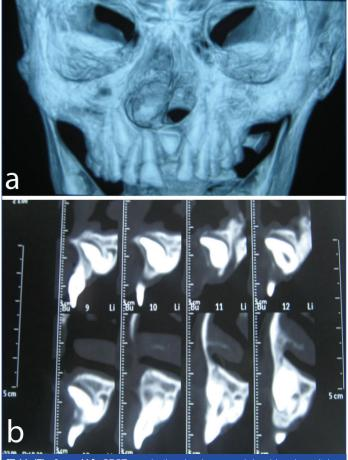

[Table/Fig-3a and b]: CBCT examination showing coronal view (a) and saggital view (b) of degree of angulation of root.

traction of the impacted tooth into proper alignment. Orthodontic traction was not possible due to the severity of the impaction and angulation. The parents opted for restoring the space with implants at later stage but prefer to have a temporary management of space resulting after surgical removal and orthodontic intervention.

Surgical extraction under general anaesthesia was planned considering the age and cooperativeness of the patient. Informed consent was taken from the parents and preanaesthesia evaluation was done by an anaesthesiologist followed by routine blood investigation to assess for clotting and bleeding time. Under general anaesthesia, the location of impacted tooth 21 was isolated and palatal mucoperiosteal flap was raised. Palatal bone was removed adequately with slow speed hand piece with round bur (No. 8), irrigation was done with normal saline to expose the impacted dilacerated tooth. Due to the insufficient access for the removal of tooth and the angulation of dilacerated root, the tooth was not removed as a whole and needed to be sectioned and extracted. The margin of the bone was smoothened with a bone file. The palatal mucoperiosteal flap was repositioned and sutured with 3-0 black braided silk (Mersilk, Ethicon, Inc., Johnson and Johnson company, USA). [Table/Fig-4a,b]. Sutures were removed after one week and the healing was

uneventful. Amoxicillin Clavunate (25-45 mg/kg/day in divided doses every 12 hours) and Acetaminophen (10-15 mg/kg/dose every 4-6 hours) for five days was prescribed. The child and parents were advised for soft cold diet for 24 hours and avoid spitting and rinsing the mouth vigorously for 48 hours. Follow-up appointment was done again after two weeks and then after four weeks complete healing of the palatal mucosa was seen [Table/Fig-5].

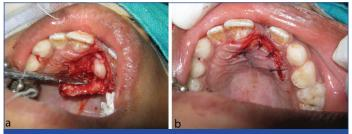

[Table/Fig-4]: Surgical extraction of impacted dilacerated tooth (a) and sutured with resorbable suture (b).

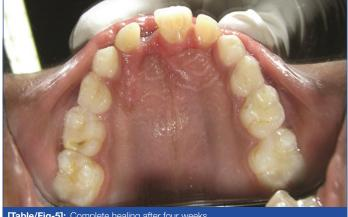

[Table/Fig-5]: Complete healing after four weeks

In the next phase, fixed orthodontic treatment was started on maxillary arch to create adequate space for the prosthetic replacement of central incisor. Initial alignment and leveling was achieved with super elastic 0.016 inch Nickel-Titanium (NiTi) wire. Bands were placed on the upper first molars, and orthodontic brackets were limited to the three permanent anterior teeth and two primary canines. Compressed nickel-titanium open coil spring 2-3 mm longer than the space required between left maxillary lateral incisor and right maxillary central incisor was inserted in order to open the required space for the replacement of missing tooth and to maintain the space for the future bridge or implant placement once the growth ceases [Table/Fig-6a-c].

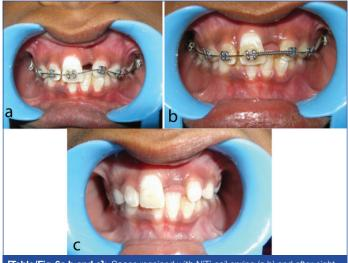

[Table/Fig-6a,b and c]: Space regained with NiTi coil spring (a,b) and after eight veeks space regained for placement of denture tooth (c).

After eight weeks of regular follow-up and orthodontic adjustments, Ribbond bridge was planned as it is a minimally invasive and costeffective procedure. A length of 3 mm-wide Ribbond (Ribbond, USA) fiber strip was cut (predetermined by dental floss) using special scissors [Table/Fig-7]. The palatal surface of teeth 11 and 22 were prepared to receive the Ribbond (Ribbond, USA). As a pontic, prefabricated acrylic denture tooth was prepared by making undercut lingual groove and bonded in place with composite. Occlusion was adjusted and polished [Table/Fig-8]. The child and the parents were instructed to not to bite hard food and objects from the temporary tooth and the bridge will help in only in aesthetics and phonation. Regular follow-up for every six months was advised.

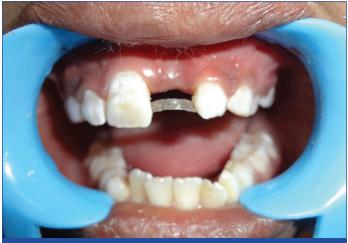

[Table/Fig-7]: Ribbond fibre strip placed on palatal surface of teeth 11 and 22

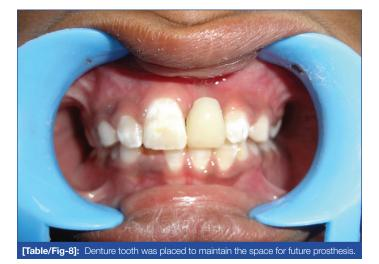

Trauma to the primary teeth can lead to devastating sequels in successor teeth. Regular follow-up was recommended so that effects on permanent teeth can be detected early and if possible can be rectified. Lenzi MM et al., has concluded that dilacerations of crown is most commonly due to intrusion of primary teeth in the apical direction or tooth avulsion [1]. In the present case, also parents gave the history of fall at early years which can be the reason of dilaceration of tooth.

The management of dilacerated teeth should start at an early age in accordance with their eruption time so that non calcified root can develop a proper spatial relationship with formed crown which is already calcified and can change its direction [2]. Failure of intervention may lead to delayed tooth eruption, midline shift, space closure due to adjacent teeth and alveolar crest height differences [3]. All the teeth that have not erupted six months after the normal eruption time are strongly recommended to be examined radiographically to determine any possible cause for the delayed eruption. Intervention should begin as early as possible, so that normal root development can continue [4]. In the present case also, the parents reported the child to the dental clinic at the age of 10 years, which resulted in space closure and thus orthodontic management was carried out.

In addition to routine clinical examination, radiographic examination is also essential for diagnosing such anomalies. CBCT is indispensable in reaching out for definitive diagnosis and in modifying and improving the treatment planning. Treatment modalities for dilacerated tooth depend on the angulation of the crown and degree of impaction [5]. In the present study, the tooth angulation does not allow surgical repositioning and orthodontic traction due to the complexity of the position of tooth [6]. Fixed orthodontic brackets with NiTi open coil spring has advantage of shape memory and super elasticity with minimum load fluctuation. This property actually helps to induce large tooth movements without replacement of the spring [7].

Considering the patient's young age, conservative temporary bridge (denture tooth type) Ribbond was used so that arch space can be conserved and it will improve the prognosis for the fixed prosthesis/ implant if planned in future. It is a bondable, polyethylene, lockstitch multidirectional reinforcement ribbon for composite resin [8]. The Ribbond's fibre strip imparts a multidirectional reinforcement to restorative materials by its unique and patented fibre weave [9].

Early detection of dilacerated tooth should be stressed by regular dental follow-up so that surgical intervention can be skipped. With any treatment, priority should be given to the patient's concerns and expectations, at the same time ensuring the overall well-being of the child.

REFERENCES

- [1] Lenzi MM, Alexandria AK, Ferreira DM, Maia LC. Does trauma in the primary dentition cause sequelae in permanent successors? A systematic review. Dent Traumatol. 2015;31(2):79-88.
- [2] McNamara T, Woolfe SN, McNamara CM. Orthodontic management of a dilacerated maxillary central incisor with an unusual sequel. J Clin Orthod. 1998:32:293-97.
- Tsai TP. Surgical repositioning of an impacted dilacerated incisor in mixed [3] dentition. J Am Dent Assoc. 2002;133(1):61-66.
- Pavlidis D, Daratsianos N, Jäger A. Treatment of an impacted dilacerated [4] maxillary central incisor. Am J Orthod Dentofacial Orthop. 2011;139(3):378-87.
- Singh N, Tripathi T, Rai P, Gupta P. Orthodontic management of dilacerated [5] impacted maxillary central incisor using closed eruption technique. Int J Orthod Rehabil, 2018;9:123-26.
- [6] Walia PS, Rohilla AK, Choudhary S, Kaur R. Review of dilaceration of maxillary central incisor: A multidisciplinary challenge. Int J Clin Pediatr Dent. 2016;9(1):90-98.
- [7] Leonardi R, Muraglie S, Crimi S. Morphology of palatally displaced canines and adjacent teeth, a 3-D evaluation from cone-beam computed tomographic images. BMC Oral Health. 2018;18:156.
- [8] CNC Daniel, Giannini M, Fernando De Goes M. Provisional anterior tooth replacement using nonimpregnated fiber and fiber reinforced composite resin materials: A clinical report. J Prosthet Dent. 2006;95:344-48.
- Mogre S. Management of crown dilaceration using natural tooth pontic: A case report. IOSR-JDMS. 2020;19(6):28-32.

PARTICULARS OF CONTRIBUTORS:

Paediatric Dentist, Private Practice, Mediclinic Airport Road Hospital, Abu Dhabi, United Arab Emirates.

NAME, ADDRESS, E-MAIL ID OF THE CORRESPONDING AUTHOR:

Ruby Shah,

1503, Bin Salama Tower, Al Nasr Street Abu Dhabi, Abu Dhabi, United Arab Emirates. E-mail: drrubyshah13@gmail.com

AUTHOR DECLARATION:

- Financial or Other Competing Interests: None
- Was informed consent obtained from the subjects involved in the study? Yes
- For any images presented appropriate consent has been obtained from the subjects. Yes

PLAGIARISM CHECKING METHODS: [Jain H et al.]

- Plagiarism X-checker: Jul 19, 2021 • Manual Googling: Oct 21, 2021
- iThenticate Software: Nov 30, 2021 (22%)

Date of Submission: Jul 10, 2021 Date of Peer Review: Aug 17, 2021 Date of Acceptance: Oct 21, 2021

Date of Publishing: Dec 01, 2021

ETYMOLOGY: Author Origin